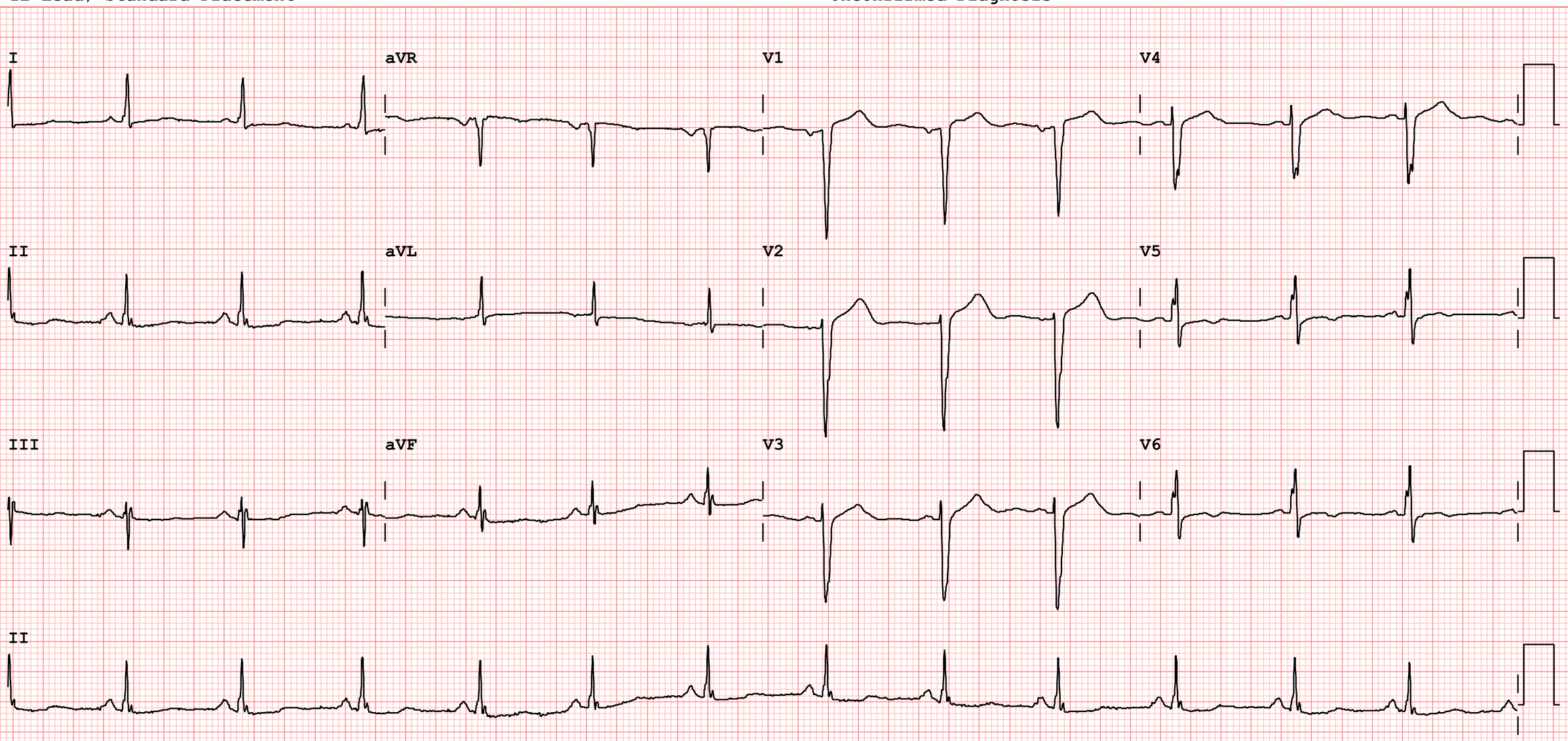
CHENNURU SAMMAIAH 25/08/2020 12:28:16

65 Years Male SRINIVASA HEART CENTRE,HNK,WGL.

Rate	78	. SINUS RHYTHM	normal P axis, V-rate 50- 99
RR	769	. BORDERLINE REPOLARIZATION ABNORMALITY	ST dep & abnormal T
PR	138	. BORDERLINE ST ELEVATION, ANTERIOR LEADS	ST >0.15mV in V1-V4
QRSD	88		
QT	380		
QTcB	433		
QTcF	415		
--AXIS--			
P	71		
QRS	32		
T	-74		

- BORDERLINE ECG -

12 Lead; Standard Placement Unconfirmed Diagnosis



Device: Speed: 25 mm/sec Limb: 10 mm/mV Chest: 10.0 mm/mV F 60~ 0.15-150 Hz 100B CL P?